# Automated Localization of Optic Disk, Detection of Microaneurysms and Extraction of Blood Vessels to Bypass Angiography

Patwari Manjiri<sup>1</sup>, Manza Ramesh<sup>2</sup>, Rajput Yogesh<sup>2</sup>, Saswade Manoj<sup>3</sup>, and Deshpande Neha<sup>4</sup>

<sup>1</sup> IMSIT, Vivekanand College, Aurangabad <sup>2</sup> Department of CS & IT, Dr. BAMU, Aurangabad <sup>3</sup> Saswade Eye Clinic, Aurangabad <sup>4</sup> Guruprasad Netra Rugnalaya, Aurangabad {manjiri.patwari,manzaramesh}@gmail.com, yogeshrajput128@gmail.com

**Abstract.** Diabetic Retinopathy is considered as a root cause of vision loss for diabetic patients. For Diabetic patients, regular check-up and screening is required. At times lesions are not visible through fundus image, Dr. Recommends angiography. However Angiography is not advisable in certain conditions like if patient is of very old age, if patient is a pregnant woman, if patient is a child, if patient has some critical disease or if patient has undergone some major surgery. In this paper we propose a system Automated Diabetic Retinopathy Detection System (ADRDS) through which fundus image will be processed in such a way that it will have the similar quality to that of angiogram where lesions are clearly visible. It will also identify the Optic Disk (OD) and extract blood vessels because pattern of these blood vessels near optic disc region plays an important role in diagnosis for eye disease. We have passed 100 images in the system collected from Dr. Manoj Saswade and Dr. Neha Deshpande and got true positive rate of 100%, false positive rate of 3%, and accuracy score is 0.9902.

Keywords: DR, OD, Lesions.

## 1 Introduction

Diabetic retinopathy, an eye disorder caused by diabetes, is the primary cause of blindness in America and over 99% of cases in India. India and China currently account for over 90 million diabetic patients and are on the verge of an explosion of diabetic populations [1]. Over time, diabetes can damage the heart, blood vessels, eyes, kidneys, and nerves. According to WHO 347 million people worldwide have diabetes. WHO projects that, diabetes deaths will increase by two thirds between 2008 and 2030. This may result in an unprecedented number of persons becoming blind unless diabetic retinopathy can be detected early [2].

For Diabetic patient regular eye check-up and screening is required [3]. Fundus image is taken to view the abnormalities. At times lesions are not visible through

fundus image, Dr. Recommends angiography. However Angiography is not advisable in certain conditions like if patient is of very old age, if patient is a child, if patient is a pregnant woman, if patient is suffering from hypertension ,stroke, or if patient has undergone some major surgery. Sometimes due to dye even a clinically healthy person will have side effects such as Dizziness or faintness, Dry mouth or increased salivation, Hives, Increased heart rate, Metallic taste in mouth, Nausea and Sneezing [4].

To overcome this problem we have come up with a computer aided system (Automated Diabetic Retinopathy Detection System), to detect DR lesions [5] at early stage, to preprocess retinal image, to detect optic disk and to extract blood vessels so that angiography can be avoided. We have applied image processing techniques using MATLAB 2012a. We have performed these operations on 100 images collected from Dr. Manoj Saswade, Dr. Neha Deshpande and got true positive rate of 100%, false positive rate of 3%, and accuracy score is 0.9902.

## 2 Methodology

Computer assisted diagnosis for various diseases is very common now a days and medical imaging plays a vital role in such diagnosis. Image processing techniques can help in detecting, lesions at early stage, localization of optic disc and extractions of blood vessels to bypass Angiography. The proposed System "Automated Diabetic Retinopathy Detection System" has five stages(fig 1). In first stage preprocessing is done to remove the background noise from input fundus image. Mask of input image is obtained using thresholding technique in the second stage. In the third stage Optic disc is localized using Speeded Up Robust Features techniques. Blood vessels are extracted in the fourth stage using 2-D median filters. In the last stage lesions are detected with the help of intensity transformation function.

#### 2.1 Stage I (Preprocessing)

The Preprocessing is done to remove noise (pixel whose color is distorted) from background and to enhance the image [6]. In the first stage of preprocessing green channel is taken out, because green channel shows high intensity as compare to red and blue. For enhancement of green channel, histogram equalization is used. Mathematical formula for finding green channel is as follows

$$g = \frac{G}{(R+G+B)} \tag{1}$$

Where g is a Green channel and R, G and B are Red, Green and Blue respectively. In the green channel all minute details of image can be viewed. Using red channels only boundary is visible, and in blue channel image shows lots of noise. Due to these reasons green channel is used in the proposed system [7]. For finding histogram equalization of an image following formula is used.

$$h(v) = round \left( \frac{cdf(v) - cdf_{min}}{(M \times N) - cdf_{min}} \times (L - 1) \right)$$
(2)

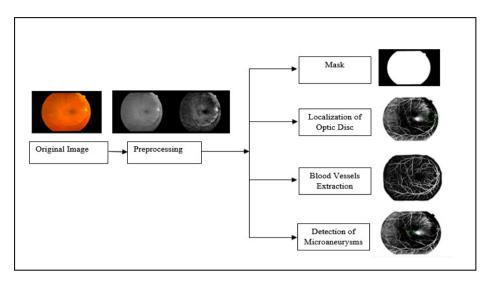

Fig. 1. Flow chart for "Automated Diabetic Retinopathy Detection System"

Here cdf\_min is the minimum value of the cumulative distribution function,  $M \times N$  gives the image's number of pixels and L is the number of grey levels. In histogram equalization frequencies of image are spread out, thus image gets enhanced [6].

#### 2.2 Stage II (Extraction of Mask)

Mask detection is necessary because it displays the exact structure of boundaries of an image. If boundaries are not proper then the image can be discarded to avoid further processing[7]. To extract the mask of fundus image red channel is considered because it is used to detect boundaries. Once red channel is taken out, thresholding[6] operation is performed.

For finding threshold function following formula is used

$$T = \frac{1}{2(m1 + m2)}$$
(3)

Where m1 & m2 are the Intensity Values. Threshold is the type of segmentation where required object is extracted from the background[6].

#### 2.3 Stage III (Optic Disk Localization)

A ganglion cell is a cell found in a ganglion, which is a biological tissue mass, most commonly a mass of nerve cell bodies. The optic nerve head in a normal human eye carries from 1 to 1.2 million neurons from the eye towards the brain. The optic disc or

optic nerve head is the location where ganglion cell axons exit the eye to form the optic nerve. The optic disc is also the entry point for the major blood vessels that supply the retina. Patten of these blood vessels near optic disc region plays an important role in diagnosis for eye disease. An Ophthalmologist checks this region to detect normal and abnormal vessels. Abnormal vessels are called as tortuous vessels. If blood vessels get tortuous then the chances of leaking the blood is more, which in turn can damage Retina. For localization of Optic Disc green channel is used as it shows high intensity for the pixel values compared to red and blue. After applying some image processing techniques seed-up robust features is used [7 to 10]. Following is the formula for Speed Up Robust Features

$$I_{\Sigma}(x,y) = \sum_{i=0}^{i \le x} \sum_{j=0}^{j \le y} I(x,y)$$
(4)

Given an input image I and a point (x; y) the integral image  $I_{\Sigma}$  is calculated by the sum of the values between the point and the origin. Figure 2 shows original images in column A and localized optic disk images in column B and C.

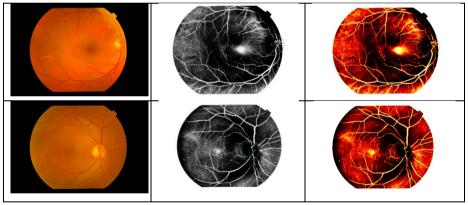

A Fundus Image

B – Optic Disc Localized Image C – Optic Disc localized color Image
 Fig. 2. Optic Disc Localization

## 2.4 Stage IV (Extraction of Blood Vessels)

For extraction of blood vessels, Image processing operations are performed on green channel image. Figure 3 shows original images in column A and Extracted blood vessels of images are shown in column B and C. Histogram equalization function is used for enhancing the green channel image followed by 2-D median filter[11 to 14]. Morphological structuring element is applied for highlighting the blood vessels of the retina.

$$I_{dilated}(i,j) = \max_{f(n,m)=true} I(i+n,j+m)$$
(5)

$$I_{eroded}(i,j) = \min_{f(n,m)=true} I(i+n,j+m)$$
(6)

Morphological open function is used for thickening the retinal

$$A \circ B = (A \ominus B) \oplus B \tag{(7)}$$

/**-**\

 $\langle \mathbf{O} \rangle$ 

Where A  $\circ$ B is morphological opening,  $\ominus$  is Erosion and  $\oplus$  is Dilation.

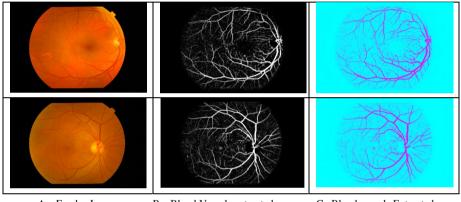

A – Fundus Image B – Blood Vessels extracted C –Blood vessels Extracted Fig. 3. Blood Vessels Extraction

To remove noise 2D median filter is used.

$$y[m,n] = median\{x[i,j], (i,j) \in \omega\}$$
<sup>(8)</sup>

Where  $\omega$  Represents a neighborhood centered around location (m, n) in the image.

In the last Threshold function is used for extracting the retinal blood vessels.

$$T = \frac{1}{2(m1+m2)}$$
(9)

Where m1 & m2 are the Intensity Values.

After using image processing techniques in the end intensity-transformation functions is used. Following is the formula for Intensity Transformation Function

$$s = T(r) \tag{10}$$

Where T is Transformation and r is Intensity

#### 2.5 Stage V (Detection of Lesions (Microaneurysm))

Microaneurysms are the first clinically detected lesions. It is Tiny swelling in the wall of a blood vessel. It appears in the retinal capillaries as a small, round, red spot. Usually they are located in the inner nuclear layer of the retina[5]. To begin with the detection of microaneurism, Green channel is taken out, which is followed by compliment function, and histogram equalization function. In figure 4 original images are shown in column A and Microaneurysm detected images are shown in column B and C.

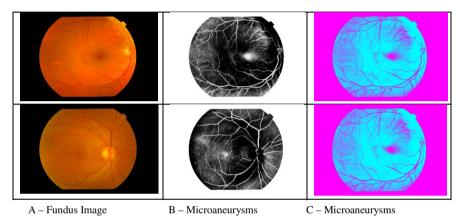

Fig. 4. Detection of Microaneurysms

## 3 Result

We have applied this algorithm on 120 images. For result analysis Receiver Operating Characteristic (ROC) curve[18] is used. This algorithm achieves a true positive rate of 100%, false positive rate of 0%, and accuracy score of 0.9902. For detection of blood vessels this algorithm achieves 0.9937 accuracy (Table1), for Optic disc detection 0.9932(Table2) and for microaneurysms 0.9962(Table 3) compared to other algorithms. We have developed GUI in matlab(Figure 5) for blood vessel extraction, detection of microaneurisms and Optic disc.

| Table 1. Comparison of optic disc |        |  |
|-----------------------------------|--------|--|
|                                   | AUC    |  |
| Rangaraj et al.                   | 0.8890 |  |
| Usman et al.                      | 0.9632 |  |
| Chandan et al.                    | 0.9100 |  |
| Ahmed et al.                      | 0.9500 |  |
| Proposed                          | 0.9932 |  |

Table 1. Comparison of optic disc

|                  | AUC    |
|------------------|--------|
| Chaudhuri et al. | 0.9103 |
| Jiang et al.     | 0.9327 |
| Staal et al.     | 0.9520 |
| Soares et al.    | 0.9614 |
| Proposed         | 0.9937 |

Table 2. Comparison of blood vessels

Table 3. Comparison of microaneurysms

|               | AUC    |  |
|---------------|--------|--|
| Yuji et al.   | 0.6700 |  |
| Sujith et al. | 0.9444 |  |
| Proposed      | 0.9962 |  |

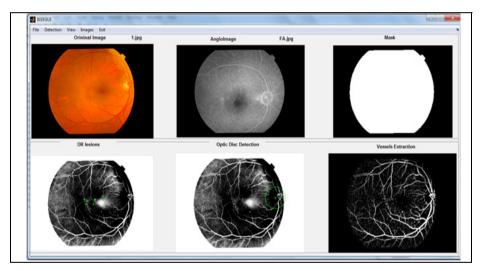

Fig. 5. Graphical User Interface

## 4 Conclusion

In the developed system "Automated Diabetic Retinopathy Detection System (ADRDS)" we have used Image processing techniques through which fundus image is processed in such a way that it has the similar quality to that of angiogram where lesions are clearly visible. System is also able to identify the Optic Disc (OD) and it can extract blood vessels. Pattern of these blood vessels near optic disc region plays an important role in diagnosis for eye disease. We have passed 120 images collected from Dr. Manoj Saswade, Dr. Neha Deshpande to this system, and we have got true positive rate of 100%, false positive rate of 3%, and accuracy score is 0.9902.

**Acknowledgement.** We are thankful to University Grant Commission (UGC) for providing us a financial support for the Major Research Project entitled "Development of Color Image Segmentation and Filtering Techniques for Early Detection of Diabetic Retinopathy" F. No.: 41 - 651/2012 (SR) also we are thankful to DST for providing us a financial support for the major research project entitled "Development of multi resolution analysis techniques for early detection of non-proliferative diabetic retinopathy without using angiography" F.No. SERB/F/2294/2013-14.

## References

- Silberman, N., et al.: Case for Automated Detection of Diabetic Retinopathy. In: Association for the Advancement of Artificial Intelligence (2010), http://www.aaai.org
- 2. (ROC Curve), http://www.who.int/mediacentre/factsheets/fs312/en/
- Patwari, M.B., Manza, R.R., Saswade, M., Deshpande, N.: A Critical Review of Expert Systems for Detection and Diagnosis of Diabetic Retinopathy. Ciit International Journal of Fuzzy Systems (February 2012), DOI: FS022012001 ISSN 0974-9721, 0974-9608 (IF 0.441)
- 4. (Angiography),
   http://www.webmd.com/eye-health/eye-angiogram?page=2
- 5. Kanski, J.J.: Clinical Ophthalmology: A Systematic Approach, 3rd edn.
- Gonzalez, R.C., Woods, R.E.: Digital Image processing. Pearson Education, New Delhi (2002)
- 7. Zhu, X., Rangayyan, R.M., Ells, A.L.: Digital Image Processing for Ophthalmology: Detection of the Optic Nerve Head
- 8. Aquino, A., et al.: Automated Optic Disc Detection in Retinal Images of Patients with Diabetic Retinopathy and Risk of Macular Edema. International Journal of Biological and Life Sciences 8(2) (2012)
- Rangayyan, R.M., et al.: Detection of the Optic Nerve Head in Fundus Images of the Retina with Gabor Filters and Phase Portrait Analysis. Journal of Digital Imaging 23(4), 438–453 (2010)
- Rajput, Y.M., Manza, R.R., Patwari, M.B., Deshpande, N.: RetinalOpticDisc Detection Using Speed Up Robust Features. In: National Conference on Computer & Management Science (CMS-2013), RadhaiMahavidyalaya, Auarngabad- 431003(MS) India, April 25-26 (2013)
- 11. Jiméneza, S., Alemanya, P., et al.: Automatic detection of vessels in color fundus images. Sociedad Española de Oftalmología (2009)
- Reza, A.W., et al.: Diabetic Retinopathy: A Quadtree Based Blood Vessel Detection Algorithm Using RGB Components in Fundus Images. Received: Published by Elsevier España, s.larchsocespoftalmol 85(3), 103–109 (2010), Media, LLC 2007
- Vijayachitra, S., et al.: Analysis Of Diabetic Retinopathy Images Using Blood Vessel Extraction. International Journal of Advanced Engineering Research and Studies E-ISSN2249–8974 IJAERS/Vol. I/ Issue II/January-March, 2012/89-91 Research Article (2012)
- Rajput, Y.M., Manza, R.R., Patwari, M.B., Deshpande, N.: Third National Conference on Advances in Computing(NCAC-2013). In: Third National Conference on Advances in Computing(NCAC-2013), March 5–6, North Maharashtra University, Jalgaon (2013)

- Akram, U.M., et al.: Automated Detection of Dark and Bright Lesions in Retinal Images for Early Detection of Diabetic Retinopathy. In: Received: 1 August 2011 / Accepted: 25 October 2011 / Published online: 17. Springer Science+Business Media, LLC (November 2011)
- Poddar, S., et al.: Quantitative Clinical Marker Extraction from Colour Fundus Images for Non-Proliferative Diabetic Retinopathy Grading. In: International Conference on Image Information Processing (2011)
- 17. (ICIIP 2011) (ICIIP 2011) 978-1-61284-861-7/11/\$26.00 ©2011 IEEE
- Singh, N., et al.: Automated Early Detection of Diabetic Retinopathy Using Image Analysis Techniques. International Journal of Computer Applications 8(2), 975–8887 (2010)
- 19. (Blood Vessels Diameter), http://www.vassarstats.net/roc1.html
- Patwari, M.B., Manza, R.R., Rajput, Y.M., Saswade, M., Deshpande, N.K.: Review on Detection and Classification of Diabetic Retinopathy Lesions Using Image Processing Techniques (IJERT) 2(10) (October 2013) ISSN: 2278-0181
- Patwari, M.B., Manza, R.R., Rajput, Y.M., Deshpande, N.K., Saswade, M.: Extraction of the Retinal Blood Vessels and Detection of the Bifurcation Points. IJCA (September 18, 2013) ISBN : 973-93-80877-61-7
- 22. Hatanaka, Y.: Automated microaneurysm detection method based on double-ring filter and feature analysis in retinal fundus images. 978-1-4673-2051-1/12 IEEE
- SujithKumar, S.B., et al.: Automatic Detection of Diabetic Retinopathy in Non- dilated RGB Retinal Fundus Images. International Journal of Computer Applications 47(19), 888– 975 (2012)
- Reza, A.W., et al.: Diagnosis of Diabetic Retinopathy: Automatic Extraction of Optic Disc and Exudates from Retinal Images using Marker-controlled Watershed Transformation. J. Med. Syst., doi:10.1007/s10916-009-9426-y